

<p><b>【Event】</b> The 6th Indonesian Endoscopy Case Teleconference</p>	<p><b>【Comments】</b> Three cases were presented in this conference: Colitis with multiple polyps at colon, ERCP in multiple choledocholithiasis with periampullary diverticle and distal CBD stricture and suspected IBD with luminal narrowing caused by extraluminal enforcement and suspected ileocolic fistula, diverticula, multiple lymphadenopathy, and multiple cholecystolithiasis that were planned for laparotomy biopsy.</p>
<p><b>【Date】</b> 2017.04.27</p>	
<p><b>【Venue】</b> U of Indonesia (Indonesia), Airlangga U (Indonesia), Padjadjaran U (Indonesia), Diponegoro U (Indonesia), Gadjah Mada U (Indonesia), Sebelas Maret U Dr. Moewardi Hosp (Indonesia), Hasanuddin U (Indonesia), Brawijaya U (Indonesia), Fatmawati H (Indonesia), Persahabatan Hosp (Indonesia), Kyushu U Hosp (Japan)</p>	



Monitor shows connected sites.

Picture taken at: Kyushu University Hospital



Teleconference view at Sebelas Maret University.

Picture taken at: Sebelas Maret U Dr. Moewardi Hosp



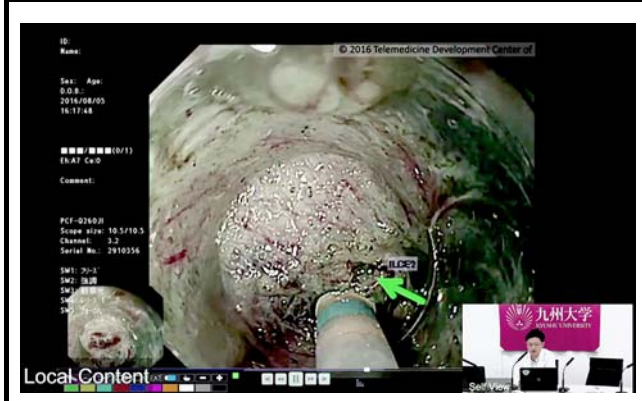

A presented movie.

Picture taken at: Kyushu University Hospital



Teleconference view at Brawijaya University.

Picture taken at: Brawijaya University



Teleconference view at Padjadjaran University.

Picture taken at: Padjadjaran University



Teleconference view at University of Indonesia.

Picture taken at: University of Indonesia